

Original Research Article

Histopathological Study of Non-Neoplastic Space Occupying Lesions (SOLs) of Central Nervous System: A Study from a Tertiary Care CentreSama Sneha Reddy¹, Sudula Mrudula²¹Assistant Professor, ²Professor, Department of Pathology, Medciti Institute of Medical Sciences, Medchal Mandal, Ghanpur, Ranga Reddy District, Telangana 501401, India.**Corresponding Author:**

Sudula Mrudula, Professor, Department of Pathology, Medciti Institute of Medical Sciences, Medchal Mandal, Ghanpur, Ranga Reddy District, Telangana 501401, India.

E-mail: mrudula29sudula@gmail.com

Received on 24.07.2019,

Accepted on 26.08.2019

Abstract

Introduction: Unlike in other systems, CNS has predominantly neoplastic lesions in comparison with the non-neoplastic ones. However, non-neoplastic CNS lesions are a mimico neoplastic lesions posing histopathological diagnostic challenge. In the present study we made an attempt to exclusively study the SOLs of CNS which were non-neoplastic. *Aim of the study:* To document the histopathological spectrum of non-neoplastic SOLs of the CNS. *Materials and Methods:* Atwo-year prospective study in the department of Pathology, Medciti Institute of Medical Sciences, Ghanpur, Telangana analysed biopsies of the central nervous system. The non-neoplastic lesions were analyzed for incidence and histopathological spectrum. *Results:* A total of 255 CNS SOLs were received out of which 24 were non-neoplastic incidence being 9.4%. The patients age ranged from 8 to 70 years. There were 15 male and 9 female patients, the male to female ratio being 1.6:1. 45.8% cases were cystic lesions, 25% cases showed gliosis and 29.1% cases were of infectious etiology. *Conclusion:* Almost 10% of SOLs in the CNS are of non-neoplastic etiology ranging from cystic lesions to gliosis to treatable infectious causes. Histopathological examination of SOLs of CNS is mandatory to distinguish neoplastic versus non-neoplastic lesions. Often the infectious agent can be identified which helps to institute appropriate therapy.

Keywords: CNS; Cysts; Gliosis; Infections.**How to cite this article:**

Sama Sneha Reddy, Sudula Mrudula. Histopathological Study of Non-Neoplastic Space Occupying Lesions (SOLs) of Central Nervous System: A Study from a Tertiary Care Centre. Indian J Pathol Res Pract. 2019;8(5):639-644.

Introduction

SOLs of the CNS can be caused by a variety of infections, neoplasms, inflammatory or vascular diseases. Identification of non-neoplastic causes

from neoplastic lesions is important because a misdiagnosis can lead to unwarranted extended neurosurgery.¹ Non-neoplastic SOLs of CNS often mimic neoplastic conditions but the management and prognosis of these conditions is totally different.

The current advances in diagnostic and therapeutic modalities have led to detection of varied CNS neuropathologic processes with increasing frequency. This makes it all the more important to have correct diagnosis of the SOL. The gold standard being histopathological examination to institute appropriate therapy.²

Aim of the study

To study the spectrum of non-neoplastic SOLs of the CNS.

Materials and Methods

This prospective study was conducted in Medicti Institute of Medical Sciences from August 2013 to August 2015. performed in the department of Neurosurgery. These tissue specimens were submitted to the department of Pathology for histopathological examination. All the tissue specimens were fixed in adequate amount of 10% neutral buffered formalin and were submitted for routine histopathological processing. The

paraffin blocks were made and sections were cut at 5 microns thickness and examined for light microscopy. Special stains were used as and when necessary. The clinical details were noted from the request forms regarding the patient age, gender, presenting complaints, examination, various investigations done and also the imaging studies like computed tomography and Magnetic resonance imaging reports were noted. The non-neoplastic lesions were studied for incidence and patient demographics.

Observations and Results

A total of 255 biopsies of SOLs of Central Nervous System (CNS) were received. 24 (9.4%) cases were non-neoplastic while 90.5% were neoplastic. There were 15 males and 9 females; the male to female ratio was 1.6:1. The patients were aged 8 years to 70 years. Cystic lesions were predominant accounting for 45.8% cases, followed by gliosis in 25% cases. Infectious aetiology was seen in 29.1% cases (Table 1).

Table 1: Age distribution of non-neoplastic SOLs of CNS

| Age in years | Infection/Inflammation/Gliosis | | Cystic lesions | | Total |
|--------------|--------------------------------|----------|----------------|----------|-----------|
| | Males | Females | Males | Females | |
| 1-10 | - | - | 1 | - | 1 |
| 11-20 | 2 | - | 2 | 1 | 5 |
| 21-30 | 1 | 3 | 3 | 2 | 9 |
| 31-40 | 2 | 1 | - | - | 3 |
| 41-50 | 2 | - | 1 | 1 | 4 |
| 51-60 | 1 | - | - | - | 1 |
| 61-70 | - | 1 | - | - | 1 |
| Total | 8 | 5 | 7 | 4 | 24 |

Most of the cases of non-neoplastic lesions were seen in the 11-30 year age group (Table 2).

Of the 24 cases of non-neoplastic lesions, there were 2 cases of tuberculoma, 3 cases of fungal

infections, 1 case each of cysticercosis and chronic non-specific infection, 6 cases of gliosis, 11 cases of cysts. The encountered 5 cases of colloid cysts, 2 cases of arachnoid cyst, 3 cases of neurenteric cyst and 1 case of epidermoid cyst (Table 3).

Table 2: Histopathological diagnosis of non-neoplastic CNS SOLs

| Type of lesion | Males | Females | Total (%) |
|--------------------------------|-----------|----------|------------------|
| Tuberculoma | 1 | 1 | 2 (8.3%) |
| Fungal infection | 2 | 1 | 3 (12.5%) |
| Cysticercosis | 1 | 0 | 1 (4.1%) |
| Chronic non-specific infection | 1 | 0 | 1 (4.1%) |
| Gliosis | 3 | 3 | 6 (25%) |
| Cysts | 7 | 4 | 11 (45.8%) |
| Total | 15 | 9 | 24 (100%) |

Table 3 Cystic lesions of CNS

| Age in years | Colloid cyst | Neurenteric cyst | Arachnoid cyst | Epidermoid cyst |
|--------------|--------------|------------------|----------------|-----------------|
| 1-10 | 1 | - | - | 1 |
| 11-20 | 1 | - | 1 | - |
| 21-30 | 2 | 2 | 1 | - |
| 31-40 | - | - | - | - |
| 41-50 | 1 | 1 | - | - |
| Total | 5 | 3 | 2 | 1 |



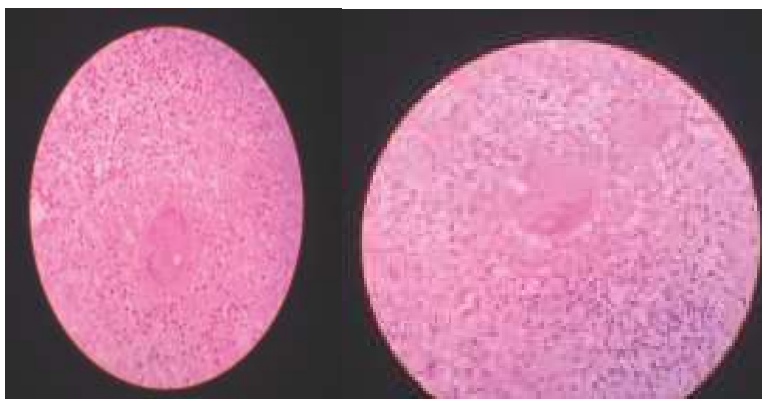

Fig. 1: Tuberculoma (Hematoxylin and eosin stain, 40X). Sections show ill-defined granulomas composed of epithelioid cells and Langhan's type giant cells.

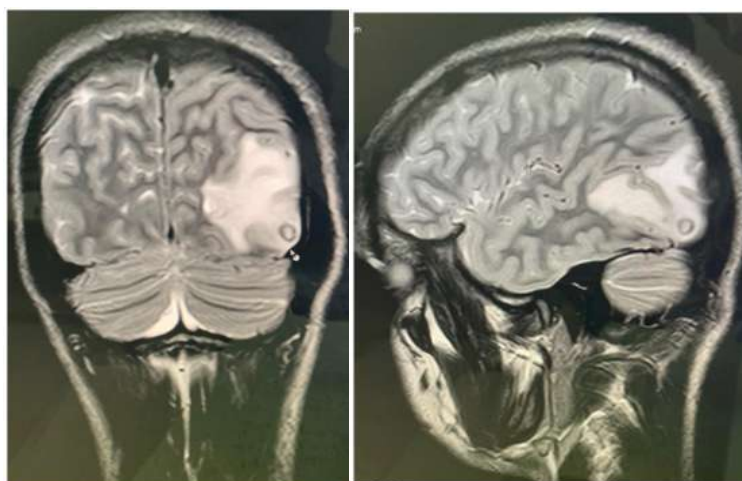

Fig. 2: Well defined T2/FLAIR with hyperintensity with hypointense rim in left parietal region, Most likely Tuberculoma.

Discussion

SOLs of CNS were reported for the first time by Louis in 1774, a fungal infection of the Dura mater. Due to availability of more and more sophisticated techniques in the field of neurosurgery, more of such tissue is being submitted for histopathology.³

Non-neoplastic lesions in CNS are relatively rare but can mimic a neoplasm posing a diagnostic challenge.⁴

A variety of non-neoplastic lesions are encountered in neuropathology practice. Infection with fungal organisms manifest their histological features based on immune status of the host.⁴ Histopathological diagnosis of majority of brain lesions is accurate and uniform, with minimal inter-observer variability and interpretation. The availability of full local clinical information is of considerable importance to the diagnostic process.⁵

Non-neoplastic mass lesions of the CNS mimic neoplasms clinically and radiographically. They cause mass effects and may also require surgical excision but preoperative diagnosis will obviate invasive wider resections.⁶

Incidence of non-neoplastic lesions: In the present study, the incidence of non-neoplastic CNS lesions was 9.4%. Sanjeev *et al.*⁷ observed the incidence of non-neoplastic lesions to be 13.6%. Adnan *et al.*⁸ from Lahore observed 22% cases of non-neoplastic origin.

Age and gender distribution: In the present study, the patient age ranged from 8 to 70 years and males predominated.

Infectious lesions: In the present study the incidence of CNS tuberculomas was 8.3%. India being one of the countries where tuberculosis is quite prevalent, CNS space occupying lesions having granulomatous inflammation of brain with AFB positive bacilli are more frequently encountered. The present study had 2 cases of tuberculosis.

Similar incidence has been reported by various studies (Table 4).

Table 4: Comparison of incidence of CNS tuberculomas with other studies

| Study | Incidence of Tuberculomas in CNS |
|---------------------------------------|----------------------------------|
| Jamjoom <i>et al.</i> ⁹ | 5% |
| Butt <i>et al.</i> ¹⁰ | 3% |
| Zimmerman <i>et al.</i> ¹¹ | 6.4% |
| Tandon <i>et al.</i> ¹² | 4.8% |
| Sanjeev <i>et al.</i> ⁷ | 3.25% |
| Present study | 8.3% |

CNS TB can assume various forms such as tuberculous meningitis, tuberculous encephalopathy, intracranial tuberculoma, intracranial tuberculous abscess, Pott's spine with or without paraplegia, non-osseous spinal cord tuberculosis, spinal tuberculous meningitis, tuberculous arachnoiditis.¹³

Ashok Kumar *et al.*¹⁴ studied 30 cases of CNS tuberculosis and observed it to be more common in young adults. The routine investigations, CSF and PCR in their study did not yield the correct diagnosis and they found CT scan yielded the correct diagnosis.

Tuberculomas are firm, avascular, spherical granulomatous masses, measuring about 2–8 cm in diameter. They are well delineated from adjacent brain tissue that shows variable edema and gliosis. The central part of granulomas may contain thick,

purulent, cheesy necrosis in which tubercle bacilli can be demonstrated. In developing countries young adults and children are predominantly affected while in developed countries it affects older patients.^{15–17}

Fungal infections in the brain are uncommon but are being increasingly reported in the last few decades'. Especially seen in transplant recipients who are on long term immunosuppressant therapy, patients on chemotherapy, HIV infected individuals, debilitated patients already having a primary fungal infection can develop hematogenous dissemination and patients having fungal infection of nearby areas like sinonasal and orbital infections.¹⁸

A variety of fungi cause infections of CNS, which can present with space occupying lesions. The type of pathology is determined by the morphology and size of the fungus and the host immune status.

Present study reported 3 cases of fungal infections among the SOLs. 2 cases had morphology comparable to mucormycosis and one that of cryptococcus. Butt *et al.*¹⁰ reported similar number of fungal infections. Jain *et al.*²⁰ observed cryptococcus as the most frequently identified fungal infection, followed by Aspergillus and Candida. Aspergillus species is the most common agent to cause intracerebral granuloma or abscess as observed by Murthy *et al.*¹⁹ study. They reviewed intracranial aspergillus granulomas and observed that most of the reported large series are from countries with temperate climate like India, Pakistan, Sudan, and Saudi Arabia. The histochemical stains like Gomori methenamine silver aid the diagnosis.

The present study had one case of neurocysticercosis which is comparable with Bashir A *et al.*²¹ and Sanjeev *et al.*⁷

A cysticercus is a liquid-filled vesicle with a 3-layer wall and scolex, and can have three different presentations in the nervous system—cystic, racemose, and mixed form.

The cystic form has roughly 7 mm cysts, single or multiple, anywhere in the brain, most frequently found on leptomeninges and the cerebral cortex. The racemose form refers to the presence of multiple cysts in the basal cisterns where the vesicles can have different sizes, and the cysts can be attached to the meninges.²²

Cysticercosis is a parasitic infection resulting from ingestion of eggs from the adult tapeworm, *Taenia solium* (*T. solium*). When cysticercosis involves the central nervous system, it is called neurocysticercosis and it is the most common

parasitic infection of the brain frequently presenting as epilepsy. It is a common disease in the developing world, including India.²³ It responds well to Albendazole and praziquantel and hence the importance of diagnosing these lesions which respond to medical treatment.

Adnan *et al.*⁸ observed 6.5% cases of necrotizing granulomatous inflammation, 3.2% cases of fungal infection and 2.2% cases abscesses. Adnan *et al.*⁸ observed dermoid cyst (2.2%), epidermoid cyst (1.6%), AV malformation (1.1%), arachnoid cyst (0.5%), colloid cyst (0.5%) and meningocele (0.5%).

Jamjoom *et al.*⁹ had 1 case of Gliosis, while the present study reported 6 cases.

Patty *et al.*²⁴ included 5 cases of cysts, while the present study reported 11 cases.

Cystic lesions

Cystic lesions in the CNS can be of different types like those containing cerebrospinal fluid (CSF), as seen in arachnoid cysts which have CSF secreting cells in their walls, cysts having non-neural epithelium like the colloid and epidermoid cysts, and craniopharyngiomas. Another large group of cysts is the one with infectious etiology such as hydatid cysts, fungal and parasitic cysts and brain abscesses due to various bacterial pathogens.²⁵

Colloid cysts are non-neoplastic epithelium-lined cysts of the central nervous system that mostly arise from the anterior third ventricle roof. These epithelium-lined, mucin-containing cysts can be found in asymptomatic patients; however, depending on their location, size, and degree of cerebrospinal fluid (CSF) obstruction, patients may present with a variety of neurological symptoms such as headaches to acute hydrocephalus.²⁶

Colloid cysts account for approximately 2% of primary brain tumors, and are mostly found in the fourth and fifth decade. Approximately 15–20% of all intraventricular masses are colloid cysts. Colloid cysts develop in the rostral aspect of the third ventricle in the foramen of Monro in 99% of cases, and despite their benign histology, they may carry high risks and neurologic complications, with a mortality reported from 3.1% to 10% in symptomatic cases or 1.2% in total.^{26,27}

In the present study, the most common type of cyst was colloid cyst followed by arachnoid cyst and then by epidermoid cyst. Din *et al.*²⁸ from Karachi observed most common type of cyst to be epidermoid closely followed by the colloid and arachnoid cysts. Sanjeev *et al.*⁷ also observed

epidermoid cysts to be the most common cysts. The present study had three cases of neurenteric cysts.

Neurenteric (NE) cysts, also called enterogenous cysts, are rare benign endodermal lesions of the central nervous system (CNS). They are approximately 3 times more common in the spine compared with the brain.²⁹ Most are found in the posterior fossa, though rare supratentorial cysts have been reported.²⁹

Preece *et al.*³⁰ observed squamous metaplasia and voluminous keratinous debris in two cases of neurenteric cysts.

Adnan *et al.*⁸ observed dermoid cyst (2.2%), epidermoid cyst (1.6%), AV malformation (1.1%), arachnoid cyst (0.5%), colloid cyst (0.5%) and meningocele (0.5%).

Gliosis: In the present study the incidence of gliosis was 25%. Gohil *et al.*³¹ observed an incidence of 14.4% of gliosis. Gliosis is seen in response to disruption of blood brain barrier that allows non-CNS molecules, such as blood and serum components, to enter the brain.³²

Conclusion

Histopathological examination of SOLs of CNS is mandatory to distinguish neoplastic versus non-neoplastic lesions.

References

1. Garg RK, Sinha MK. Multiple ring enhancing lesions of the Brain. *J Postgrad med.* 2010;56: 307–16.
2. Meshkini A, Hosse SS. Role of stereotactic biopsy in histological diagnosis of multiple brain lesions *Asian J Neurosurg.* 2013;8(2):69–73.
3. Rathod V, Bhole A, Chauhan M, *et al.* Study of clinicoradiological and clinicopathological correlation of intracranial space occupying lesions at rural centre. *The Internet Journal of Neurosurgery.* 2009;7(1):6003.
4. Prayson RA, Kleinschmidt BK. An Algorithmic Approach to the Brain Biopsy – Part II *Arch Pathol Lab Med.* 2006;130:1631–1648.
5. Murphy M, Loosemore A, Ferrer I, *et al.* Neuropathological Diagnostic Accuracy *Br J Neurosurg.* 2002;5:461–64.
6. Omay SB, Atsina KK, Baehring JM. *Handbook of neuro-oncology neuroimaging.* Second

- edition, Pg 653–665. Academic Press, 2016.
7. Sanjeev K, Bhardwaj A, Kusum A, *et al.* Intraoperative Squash Cytology of Central Nervous System and Spinal Cord Lesions with Histological Correlation. *Annals of Pathology and Laboratory Medicine.* 2016;3(2):61–72.
 8. Adnan HA, Kambhoh UA, Majeed S, *et al.* Frequency of CNS Lesions in a tertiary care hospital - a 5 year study. *Biomedica* 2017;33(1):4–8.
 9. Jamjoom ZAB. Pattern of intra-cranial space occupying lesions: experience at King Khalid University Hospital. *Ann Saudi Med.* 1989;9:3–10.
 10. Butt EM, Khan S, Chaudhary NA, *et al.* Intracranial Space occupying lesions - A morphological analysis. *Biomedica.* 2005;21:31–35.
 11. Zimmerman HM. Introduction to tumours of CNS In pathology of the Nervous system Ed. Minekler McGaw Hill. 1971.
 12. Tandon. Text Book of Neurosurg. In Ramamurthi B, Tandon PN. ed. 1980;2:742
 13. Garg RK. Tuberculosis of the central nervous system. *Postgraduate Medical Journal.* 1999;75:133–140.
 14. Ashok Kumar EA, Jijiya Bai P. A clinical study of CNS Tuberculomas. *IAIM,* 2016;3(6):101–106.
 15. Talamas O, Del Brutto OH, Garcia-Ramos G. Brainstem tuberculoma. *Arch Neurol.* 1989;46:529–535.
 16. Rajshekhkar V, Chandy MJ. Tuberculomas presenting as isolated intrinsic brain stem masses. *Br J Neurosurg.* 1997;11:127–133.
 17. Vengsarkar US, Pisipati RP, Parekh B, *et al.* Intracranial tuberculoma and CT scan. *J Neurosurg.* 1986;64:568–574.
 18. Mohan S, Jain KK, Arabi M, *et al.* Imaging of meningitis and ventriculitis. *Neuroimaging Clin N Am.* 2012;22:557–83.
 19. Murthy JM, Sundaram C, Prasad VS, *et al.* Aspergillosis of central nervous system: a study of 21 patients seen in a university hospital in south India. *J Assoc Physicians India* 2000;48:677–81
 20. Jain KK, Mittal SK, Kumar S, *et al.* Imaging features of central nervous system fungal infections. *Neurol India.* 2007;55:241–50
 21. Soomro BA, Khalid S, Alvi S. Analytic study of clinical presentation of intracranial space-occupying lesions in adult patients. *Pakistan Journal of Neurological Sciences (PJNS)* 2014;9(3):1–7.
 22. Bickerstaff ER, Cloake PC, Hughes B, *et al.* The racemose form of cerebral cysticercosis. *Brain.* 1952;75(1):1–18
 23. Garcia HH, Gonzales AE, Evans CAW, *et al.* Taenia solium cysticercosis. *Lancet.* 2003;362:547–556.
 24. Patty ISH. Central nervous system tumours a clinicopathological study Kurdistan 1st conference on biological sciences. *J Dohuk Univ.* 2008;11(1).
 25. Go KG, Hew JM, Kamman RL, *et al.* Cystic lesions of the brain. A classification based on pathogenesis, with consideration of histological and radiological features. *European Journal of Radiology.* 1993;17(2):69–84.
 26. Beaumont TL, Limbrick DD Jr, Rich KM, Wippold FJ 2nd, Dacey RG Jr. Natural history of colloid cysts of the third ventricle. *J Neurosurg.* 2016;11:1–11.
 27. Lawrence JE, Nadarajah R, Treger TD, *et al.* Neuropsychiatric Manifestations of Colloid Cysts: a review of the literature. *Psychiatr Danub.* 2015;27 Suppl 1:S3–15–20.
 28. Din N, Arshad H, Ahmad Z, *et al.* Symptomatic surgically treated non-neoplastic cysts of the central nervous system: a clinicopathological study from Pakistan. *JCPSP: Journal of the College of Physicians and Surgeons Pakistan.* 2015;25(8), 588–591.
 29. Osborn A, Blaser S, Salzman K, *et al.* Neurenteric cyst. *Diagnostic Imaging: Brain.* 2004;1-7:40–41.
 30. Preece MT, Osborn AG, Chin SS, Smirniotopoulos JG. Intracranial Neurenteric Cysts: Imaging and Pathology Spectrum. *American Journal of Neuroradiology.* 2006;27(6):1211–1216.
 31. Gohi RP, Delwadia KN, Patel KK. Diagnostic accuracy of intraoperative frozen sections in central nervous system lesions at a Tertiary care centre, Ahmedabad, India. *International Journal of Scientific Research.* 2015;4(11).
 32. Silver J, Miller JH. Regeneration beyond the glial scar. *Nat Rev Neurosci.* 2004 Feb;5(2):146–56.